


Dr.Moslim © 2008
مكتبة المجد


Dr.Moslim © 2008
C
G
4
5
F
مكتبة المجد




Dr.Moslim © 2008
B
A
1
2
مكتبة المجد


B
1




2/L






18
19


Dr.Moslim © 2008
G
F
4
5
3
7
مكتبة المجد


10
11
c


4
5
3

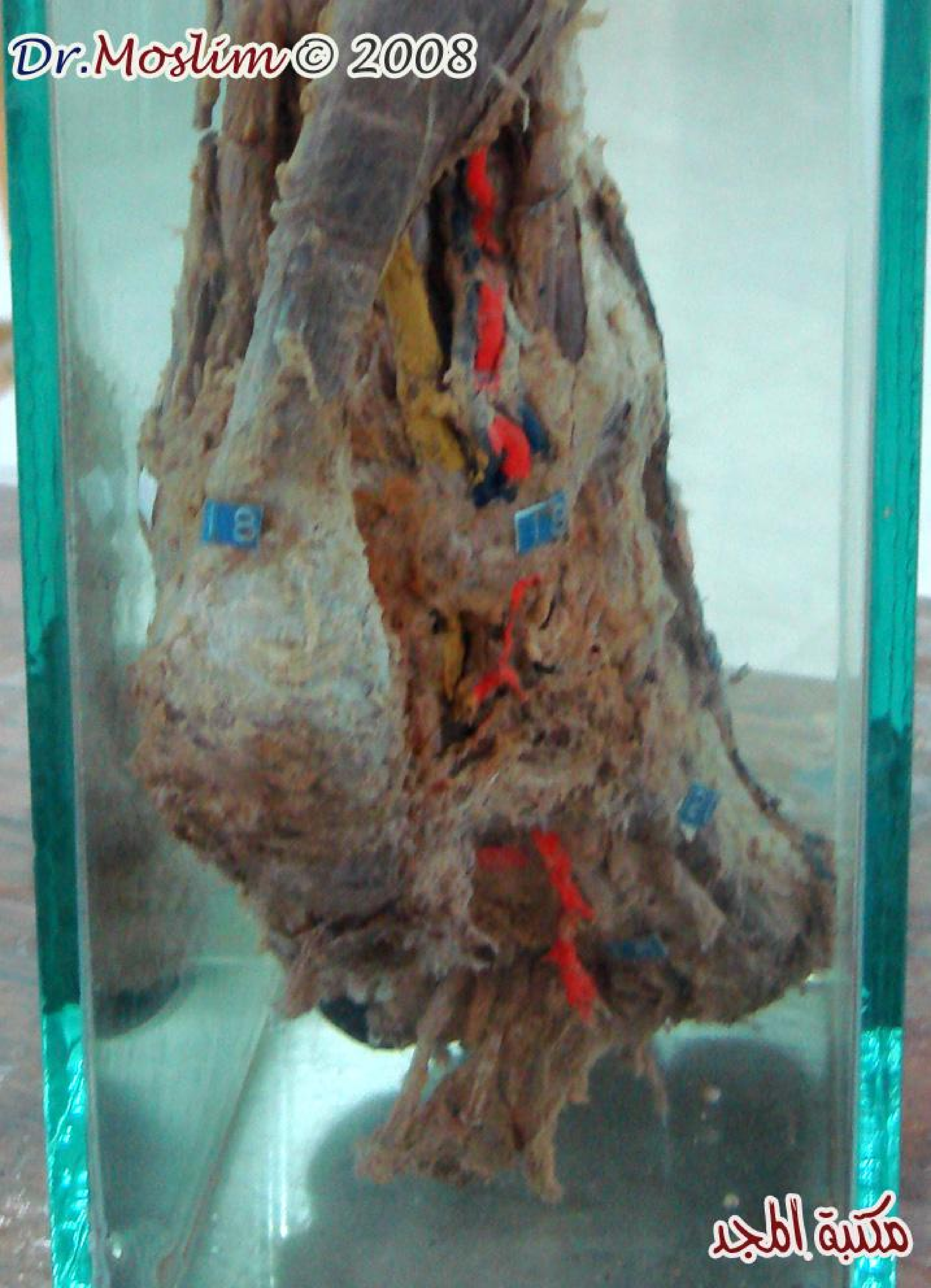
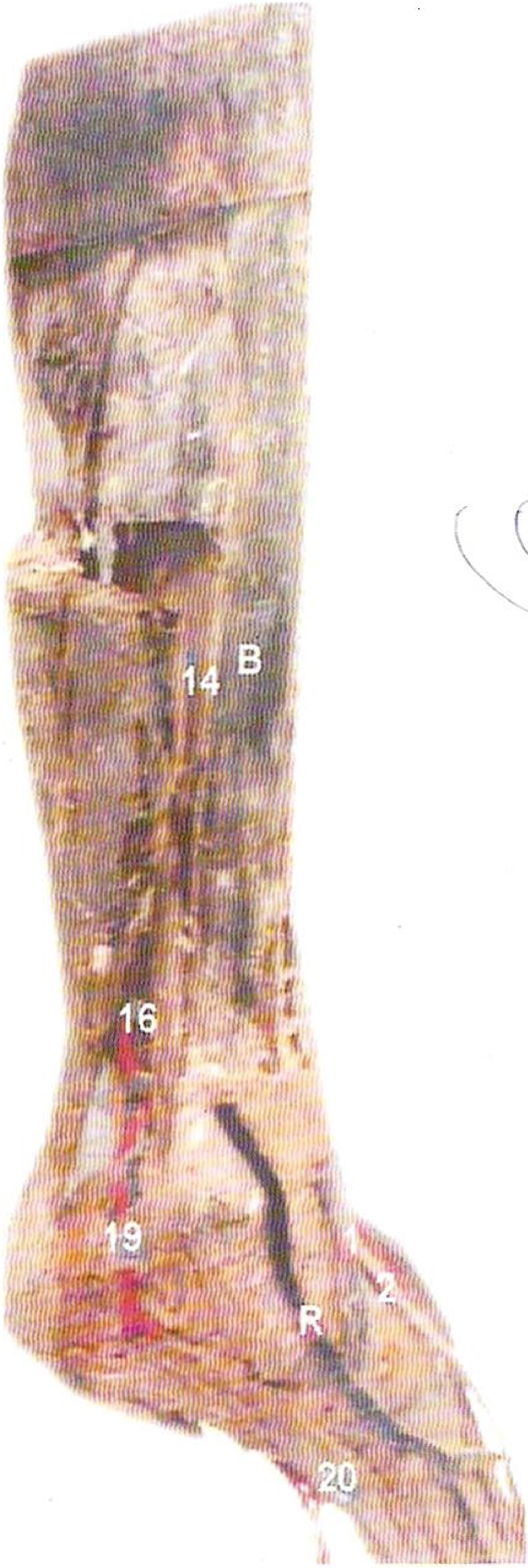
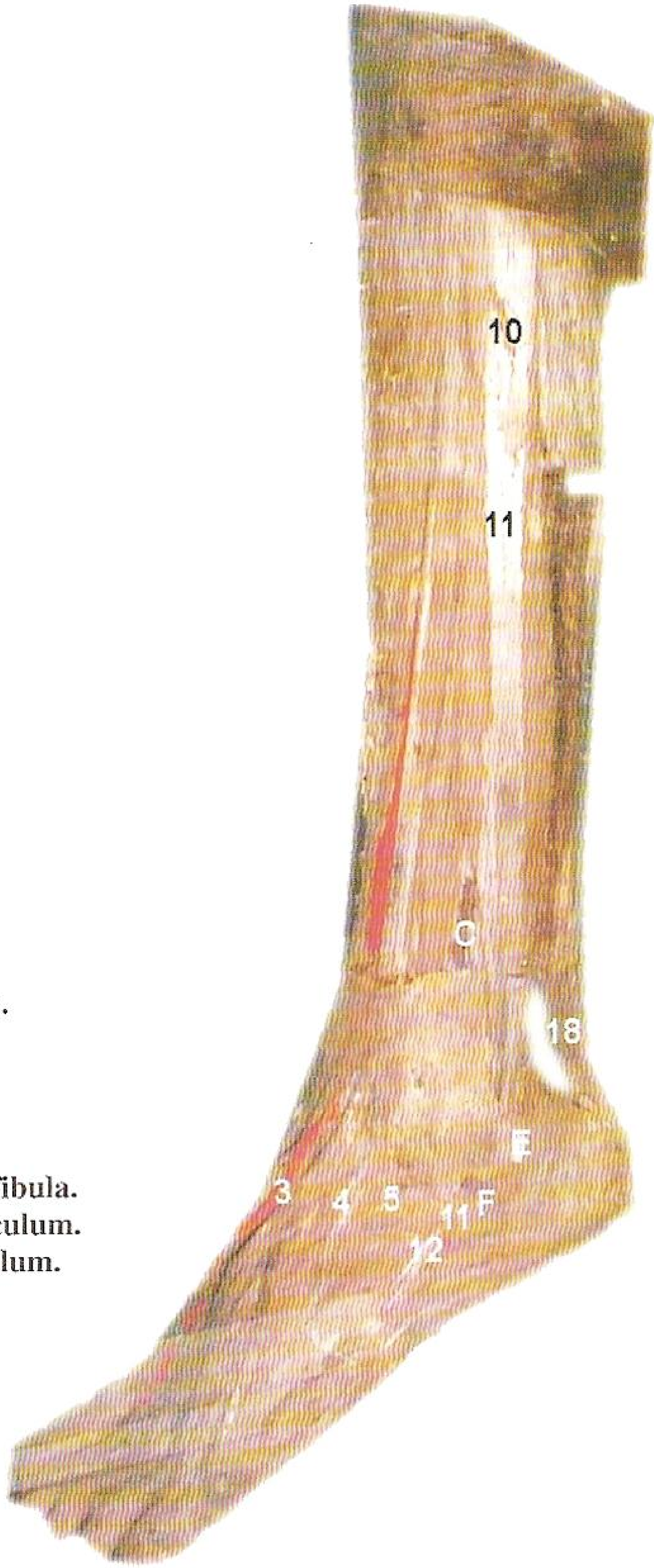


Figure 15 (Posterior compartmentof the leg)



1.Tibialis anterior.
2. Extensor hallucis longus.
14. Flexor digitorurn longus.
16.Posterior tibial artery.
17. Posterior tibial nerve.
18. Tendocalcalcaneus.
19. Flexor retinaculum.
20. Abductor hallucis.
B. Medial surface of shaft of tibia.
F. Inferior peroneal retinaculum.
R. Great saphenous vein.

Figure 14 (lateral compartment of the leg)



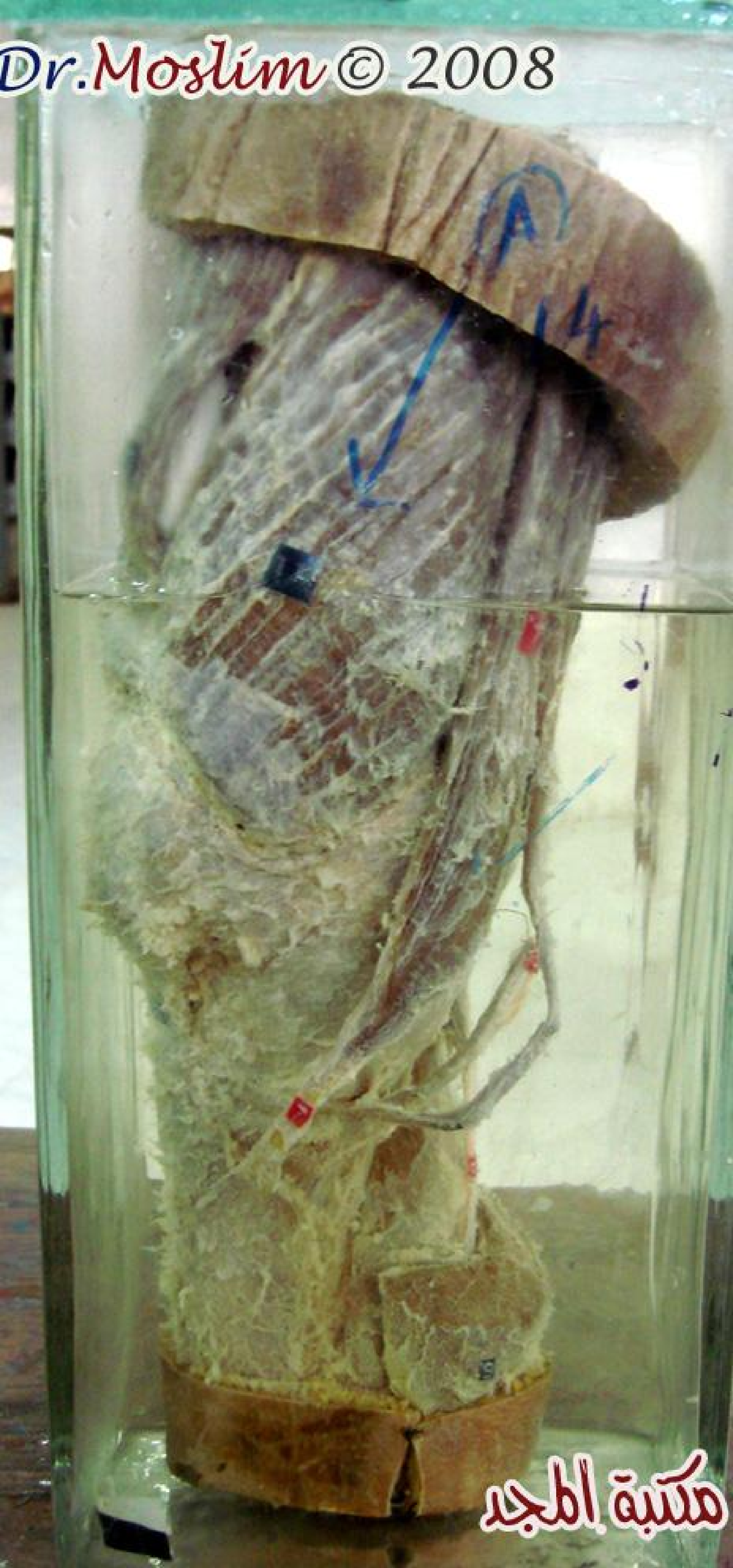
1. Dorsalis pedis.
2. peroneus tertius.
3. Extensor digitorum brevis.
10. Musculocutaneous nerve.
11. Peroneus longus.
12. Peroneus brevis
18. Tendocalcaneus.

C. Subcutaneous triangle of fibula.
E. Superior peroneal retinaculum.
F. Inferior peroneal retinaculum.






Dr.Moslim © 2008
مكتبة المجد


Dr.Moslim © 2008
مكتبة المجد

Dr.Moslim © 2008
مكتبة المجد




Dr.Moslim © 2008
مكتبة المجد


Dr.Moslim © 2008
مكتبة المجد


Dr.Moslim © 2008
3
1
مكتبة المجد


4




4
P




Dr.Moslim © 2008
مكتبة المجد


Dr.Moslim © 2008
مكتبة المجد


Dr.Moslim © 2008
25
2
9
7
12
15
مكتبة المجد






Dr.Moslim © 2008
مكتبة المجد


1
2
3

Dr.Moslim © 2008
2
7
12
12
15
مكتبة المجد

Figure 24(Lateral surface)



1. Masseter.
2. Anterior belly of digastric.
3. Posterior belly of digastric.
4. Mental foramen.
5. Stylohyoid muscl
6. Sternomastoid.
7. Thyrohyoid.
8. Myelohyoid .
9. Hyoglossus.
10. Scalenus medius.
11. Splenius capitis.
12. Levator scapulae.
13. Spinal accessory
14. Scalenus medius.
15. Thyroid gland.
16. Submandibular salivary gland.
17. Facial nerve.
18. Trapezius.
19. Phrenic nerve.
20. Brachial plexus.
21. Descends hypogl
22. Common carotid artery.
23. External carotid artery.
24. Internal carotid
25. Mandible.

X. Facial artery.
M. Hypoglossal ner
R. Lingual artery.
O. Superior thyroid artery.
H. Internal larynge nerve


Dr.Moslim©2008


Dr.Moslim©2008


Dr.Moslim © 2008
L
مكتبة المجد




Dr.Moslim © 2008
مكتبة المجد

15
14
13


Dr.Moslim © 2008
مكتبة المجد


Dr.Moslim © 2008
مكتبة المجد


Dr.Moslim © 2008
مكتبة المجد


Dr.Moslim © 2008
مكتبة المجد


Dr.Moslim © 2008
مكتبة المجد






Dr.Moslim © 2008
مكتبة المجد




Dr.Moslim © 2008
مكتبة المجد



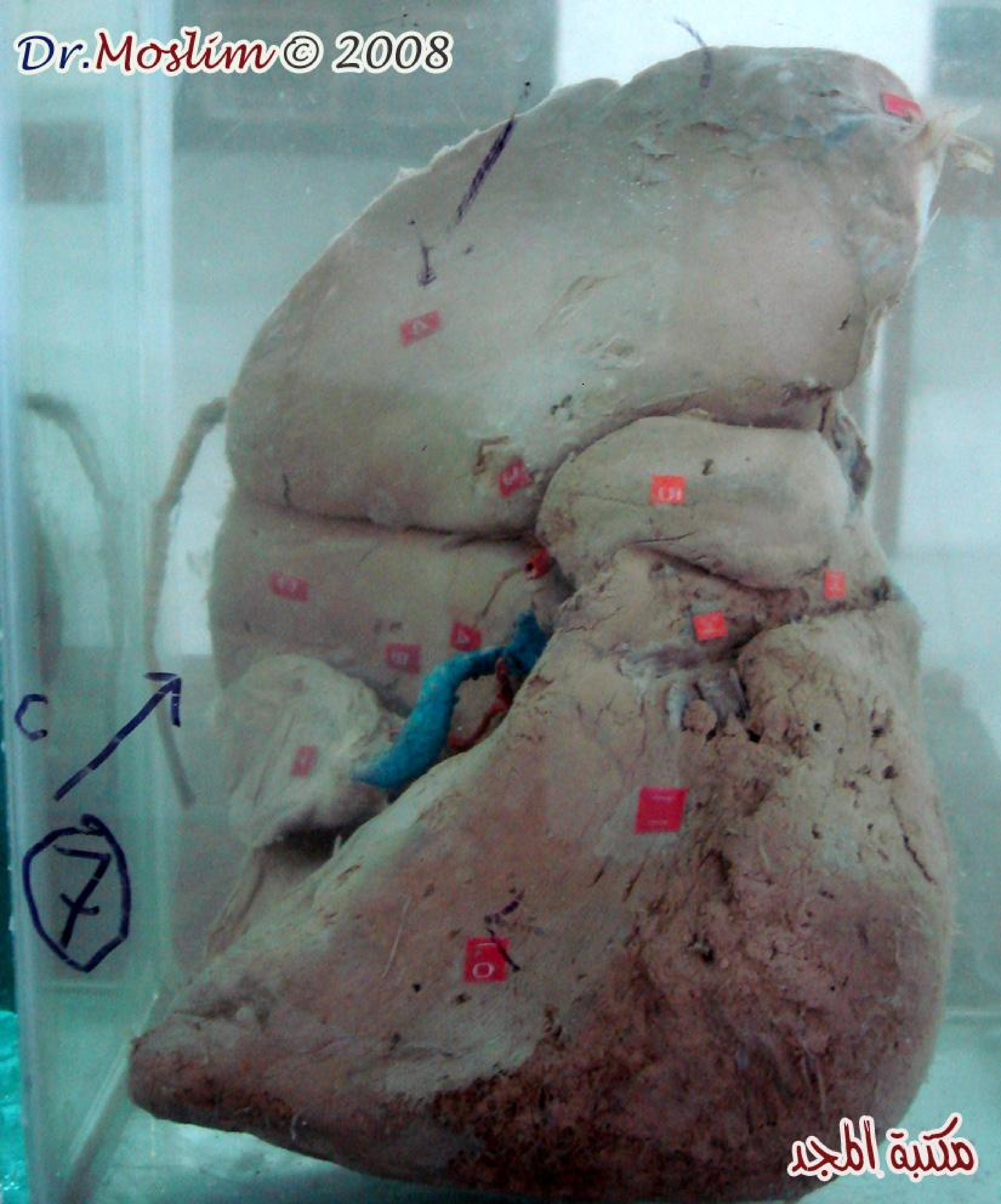



Dr.Moslim © 2008
مكتبة المجد



Dr.Moslim © 2008
C
7
مكتبة المجد

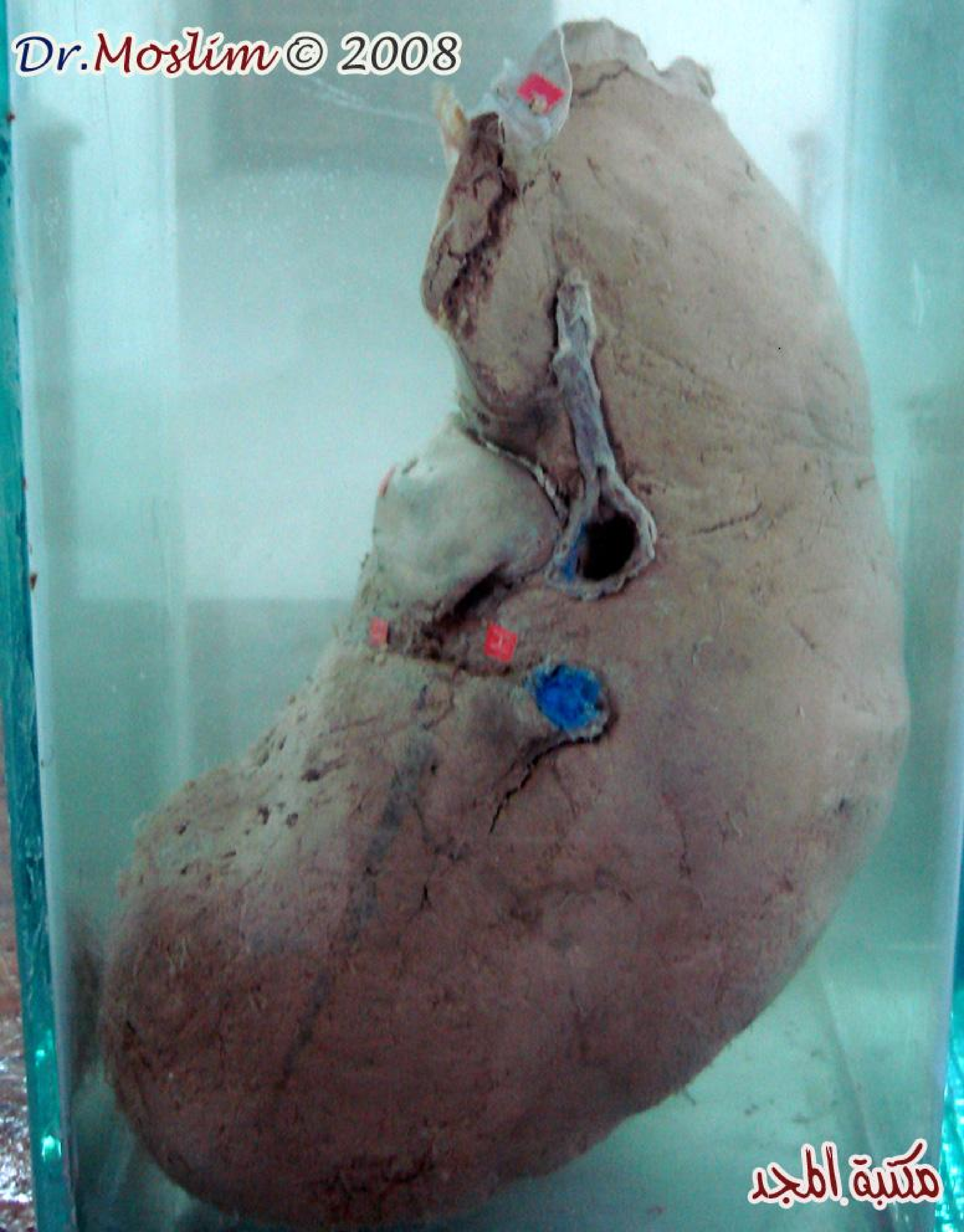


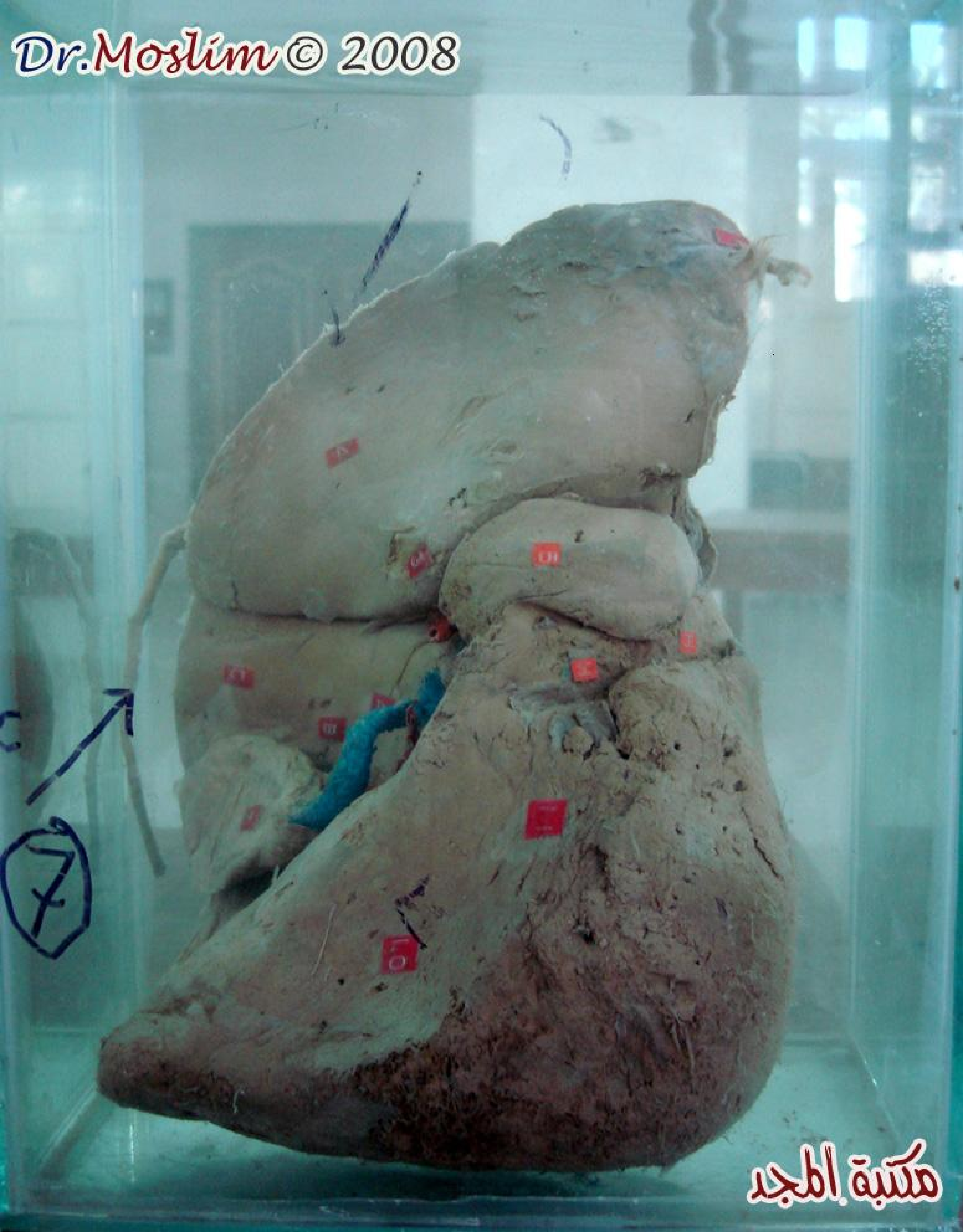

Dr.Moslim © 2008
C
7
مكتبة المجد

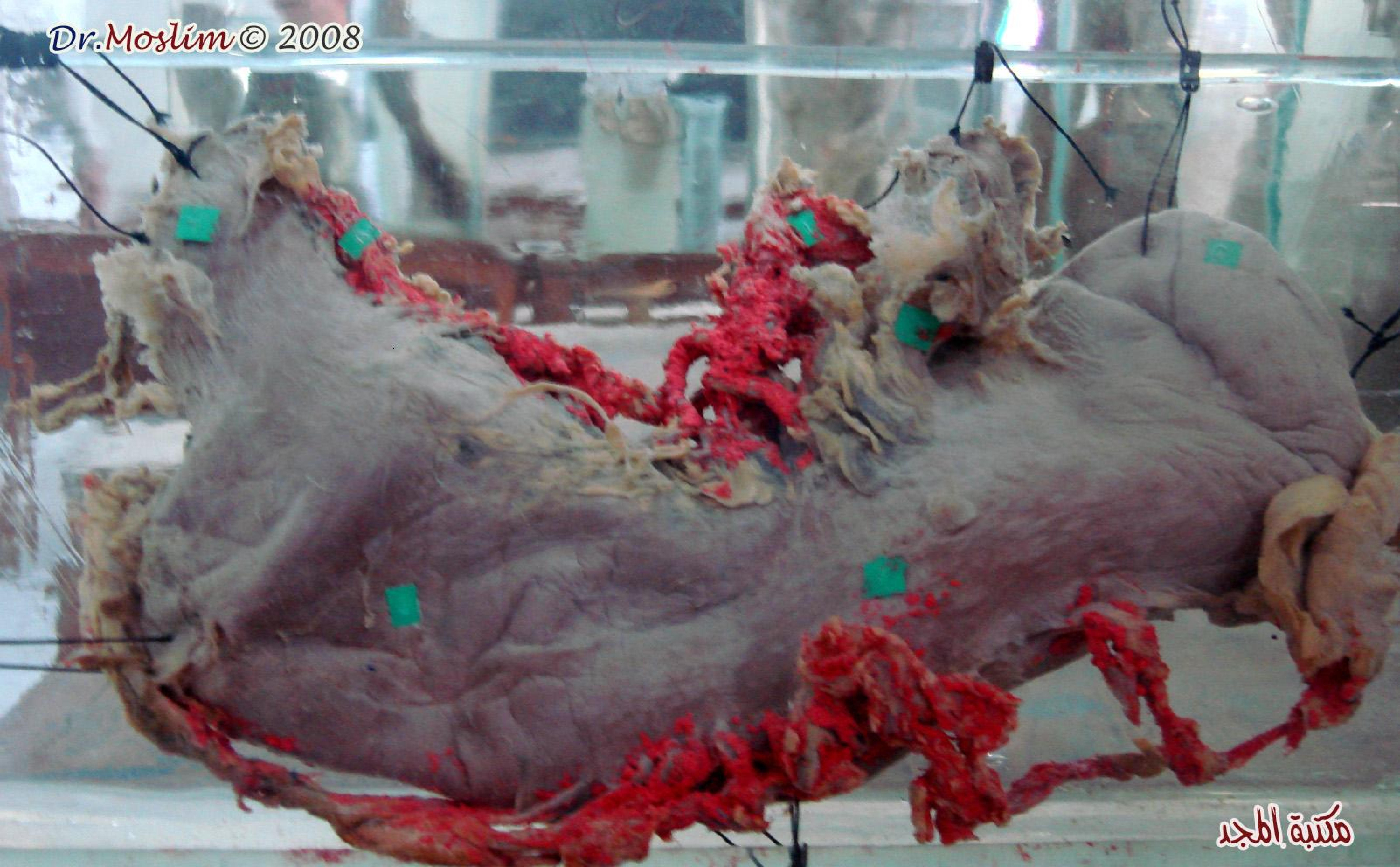

Dr.Moslim © 2008
مكتبة المجد


Dr.Moslim © 2008
مكتبة المجد

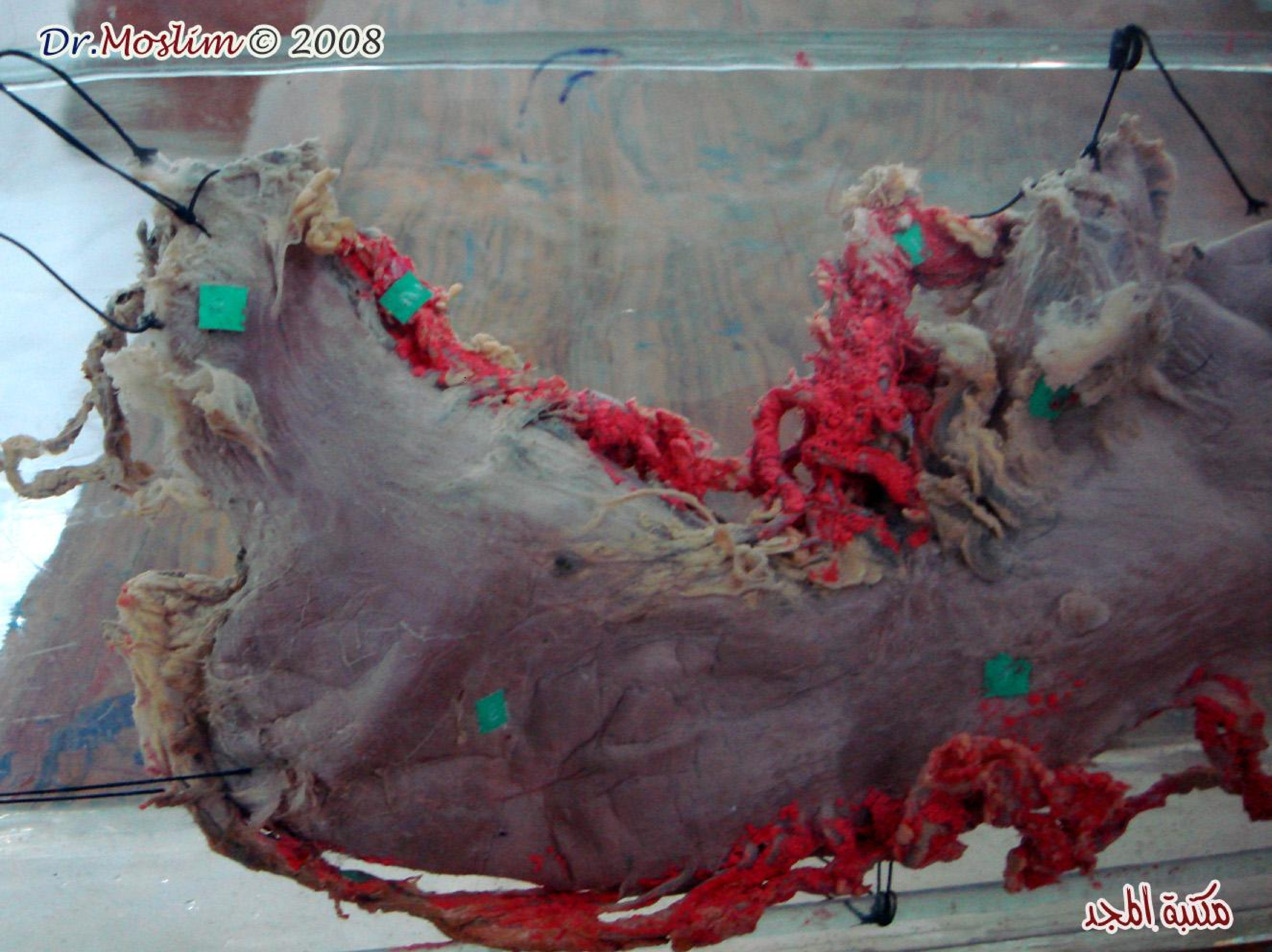



Dr.Moslim © 2008
مكتبة المجد


7

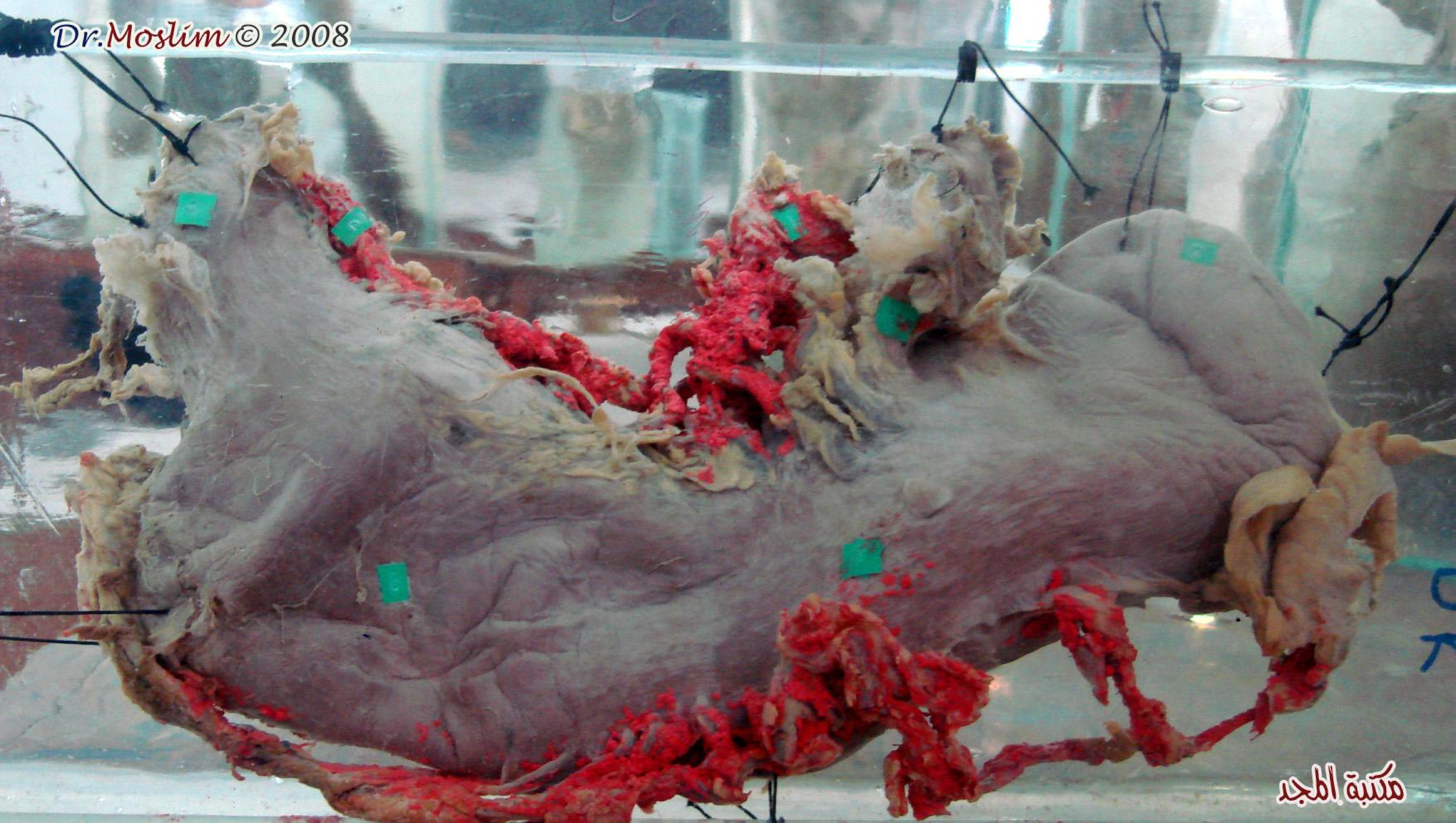







Dr.Moslim © 2008
مكتبة المجد


Dr.Moslim © 2008
OK
مكتبة المجد






Dr.Moslim © 2008
مكتبة المجد


B








Dr.Moslim © 2008
D
G
O
مكتبة المجد


Dr.Moslím © 2008
مكتبة المجد


Dr.Moslim © 2008
مكتبة المجد












Dr.Moslim © 2008
3
5
4
مكتبة المجد


Dr.Moslim © 2008
مكتبة المجد


3
5


Dr.Moslim © 2008
مكتبة المجد




Dr.Moslim © 2008
مكتبة المجد